

43 Y/O -FEMALE PATIENT

PROCEDURE PERFORMED BY JAIME R. GARZA, MD, DDS



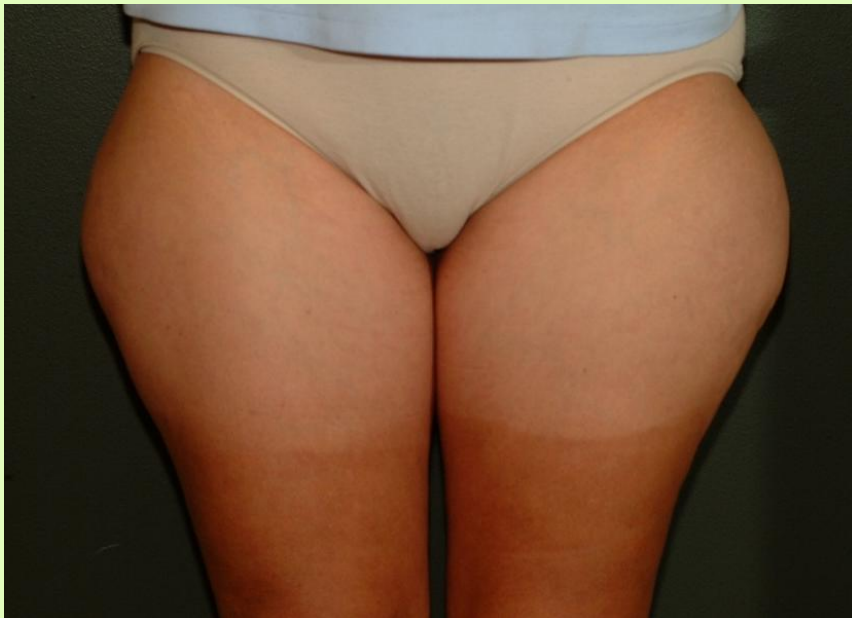

Pre-Op



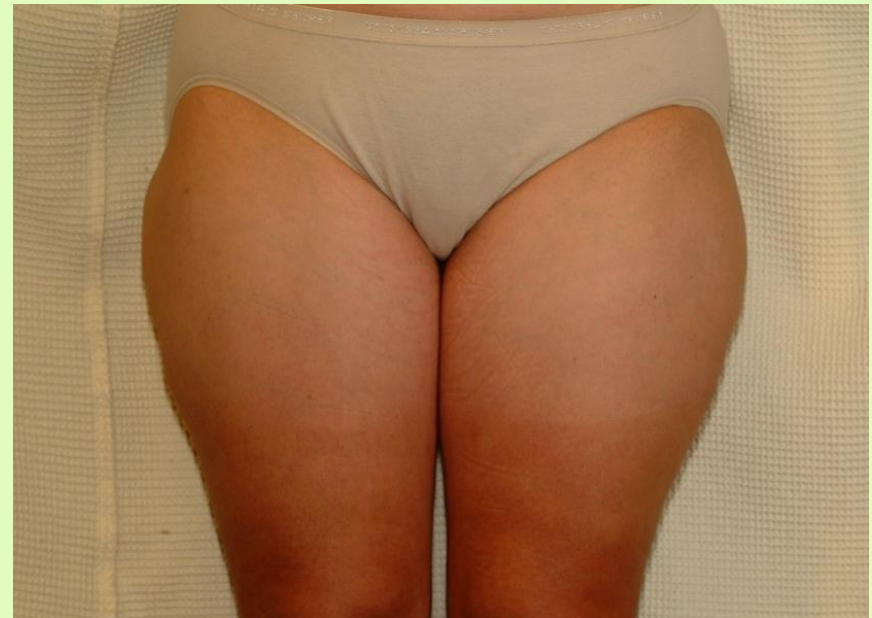

3 Months Post-Op