

51 Y/O - FEMALE PATIENT

PROCEDURE PERFORMED BY JAIME R. GARZA, MD, DDS



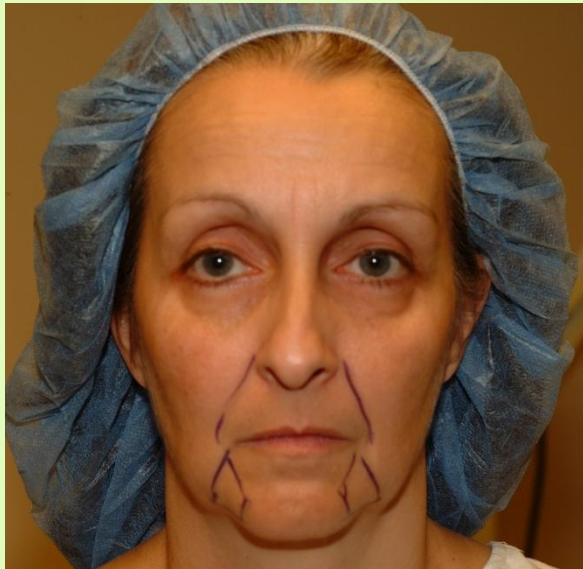

Pre-Op



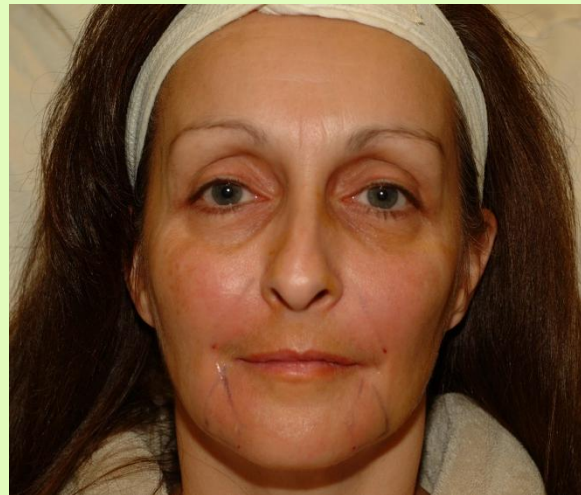

Immediately After Procedure



2 Weeks Post-Op